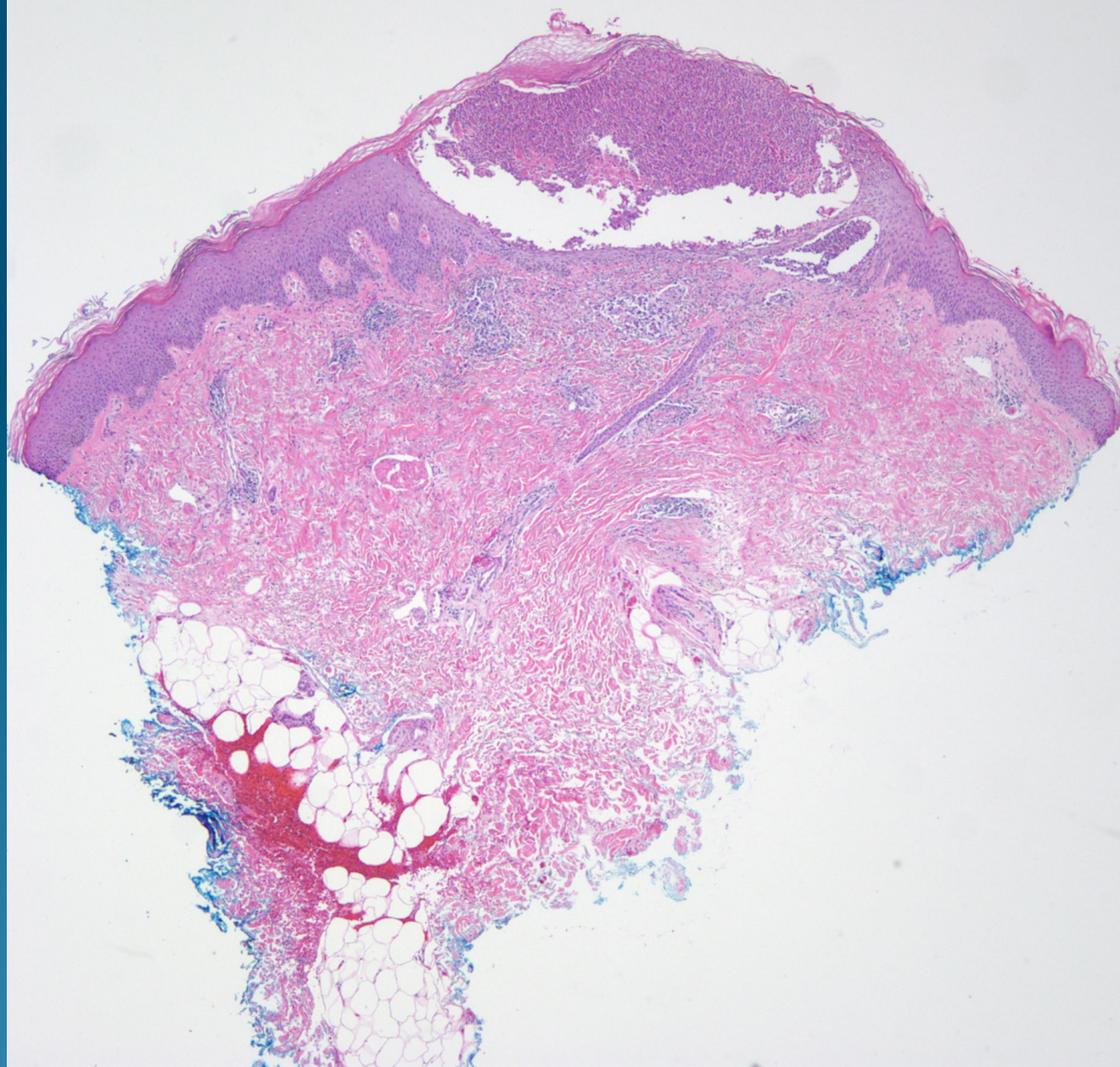
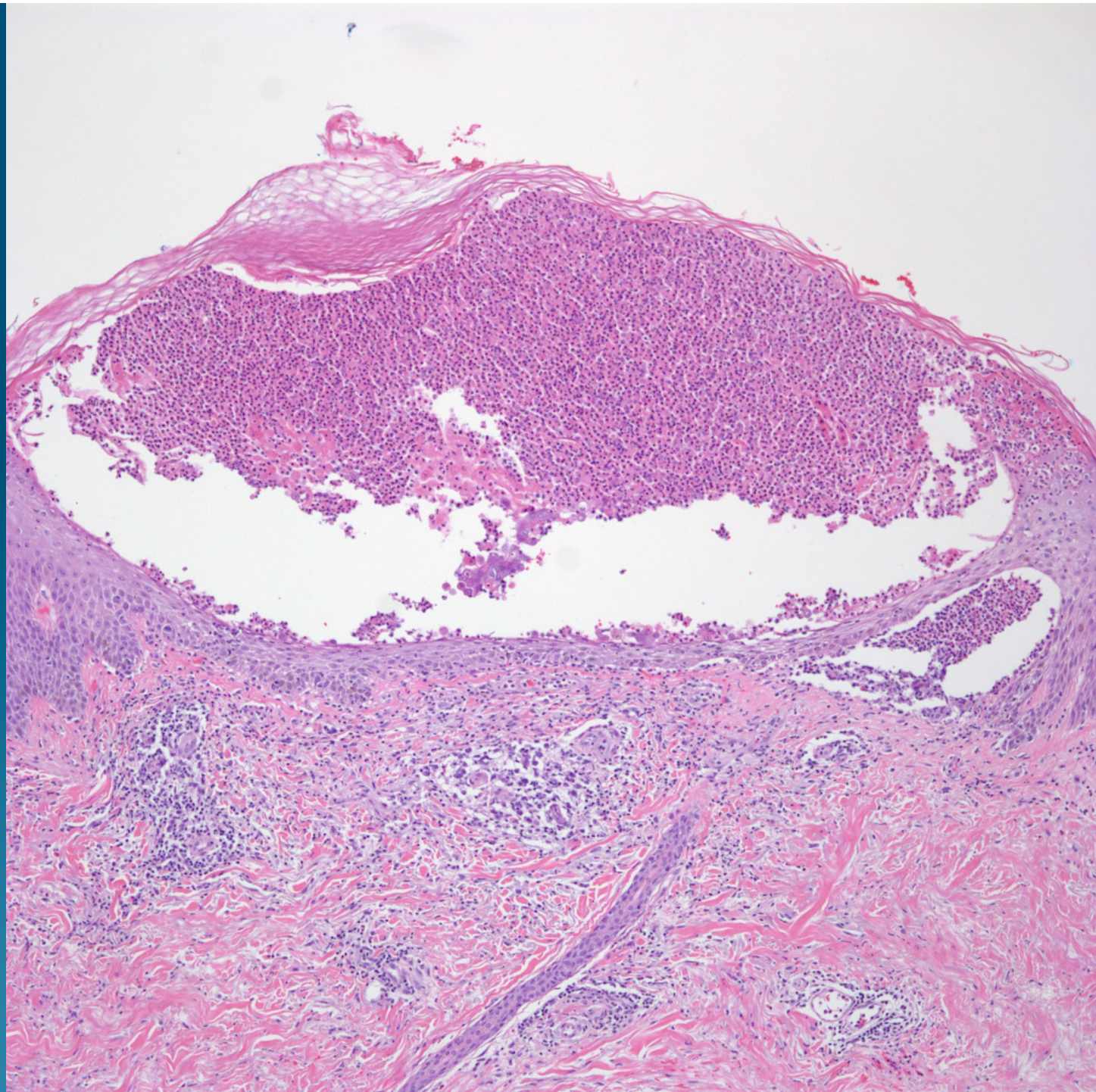
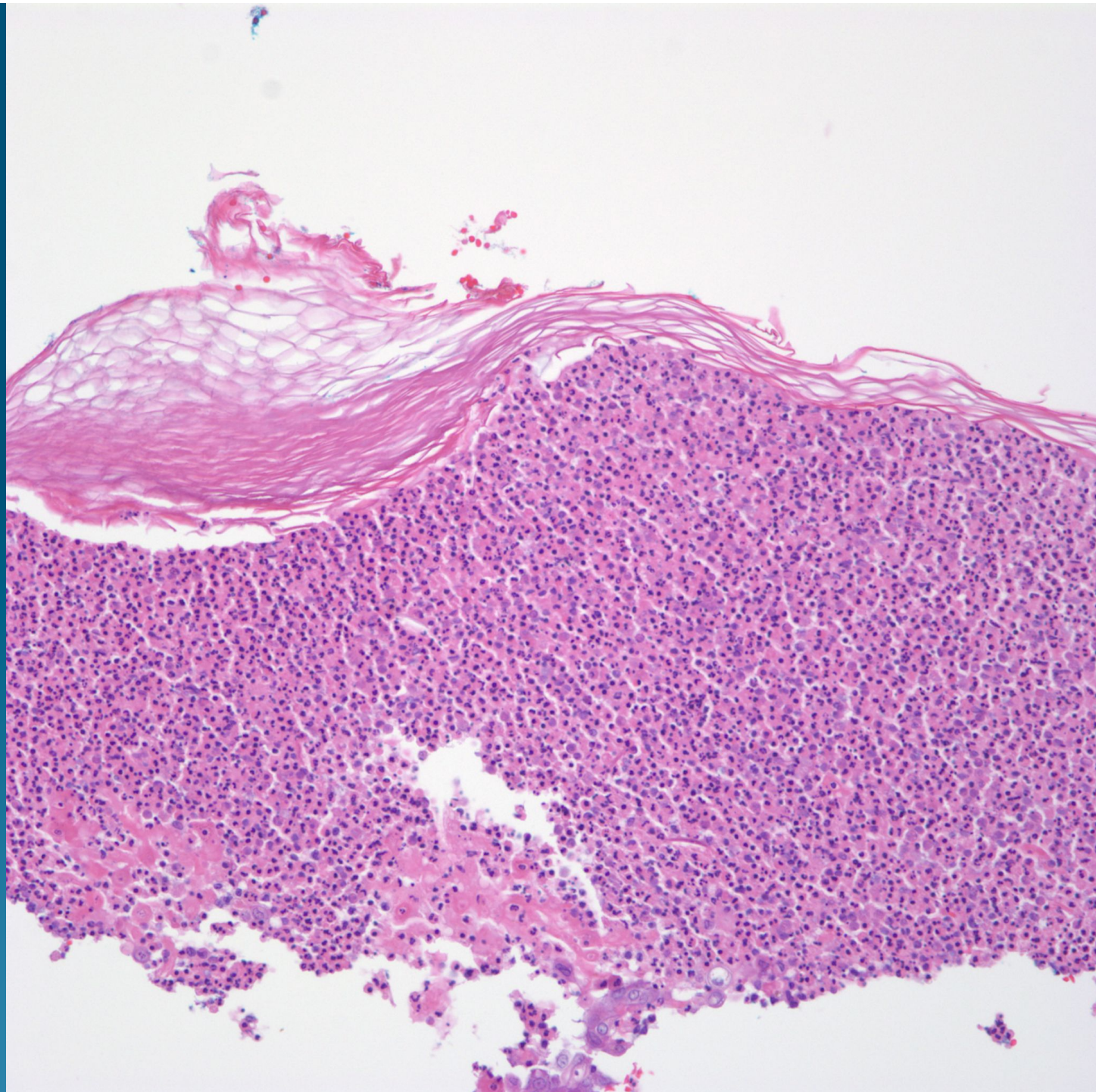
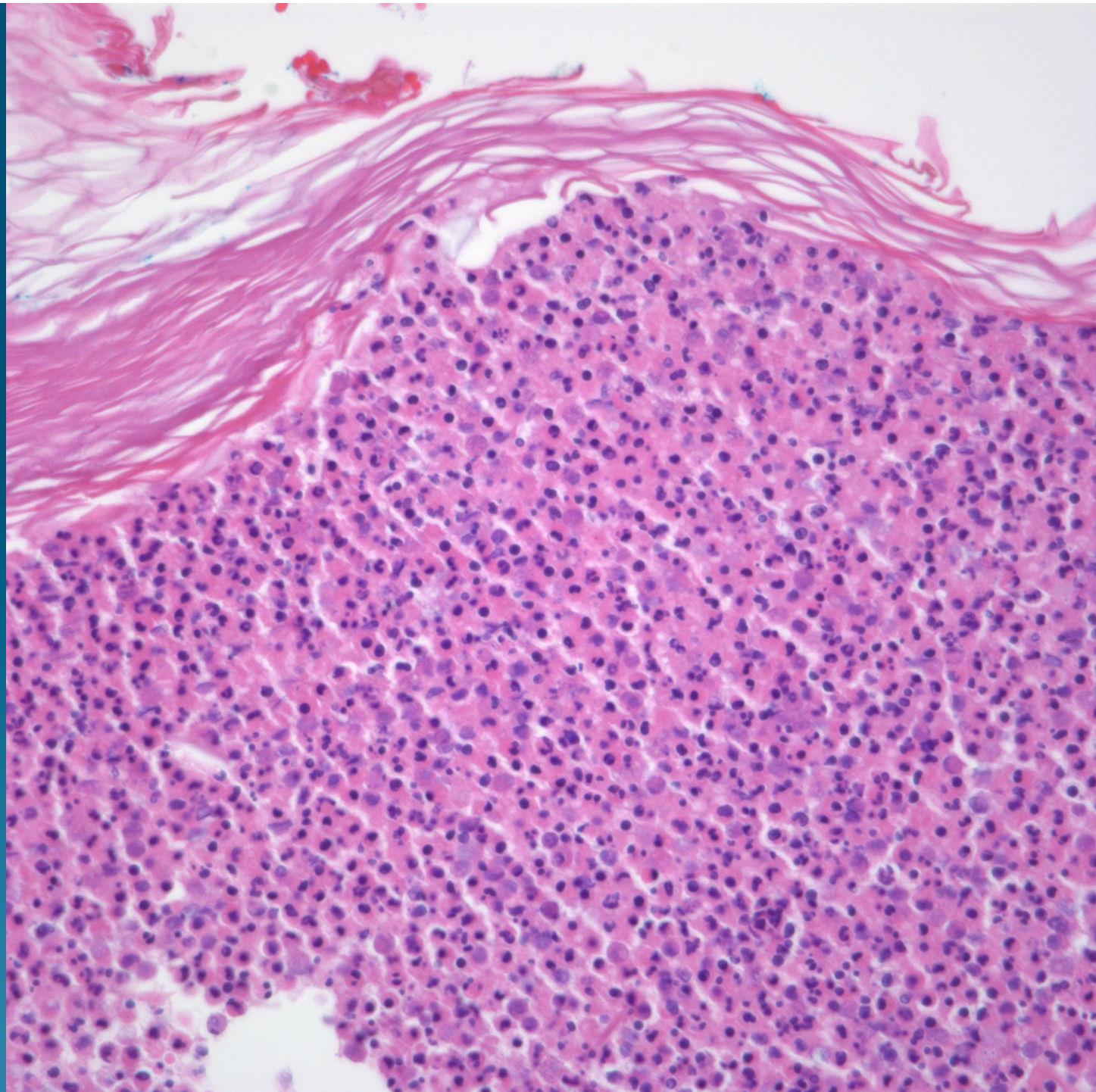










Sneddon-Wilkinson Disease (Subcorneal Pustular Dermatitis)

Subcorneal pustule with neutrophils

Minimal epidermal hyperplasia

No acantholysis

